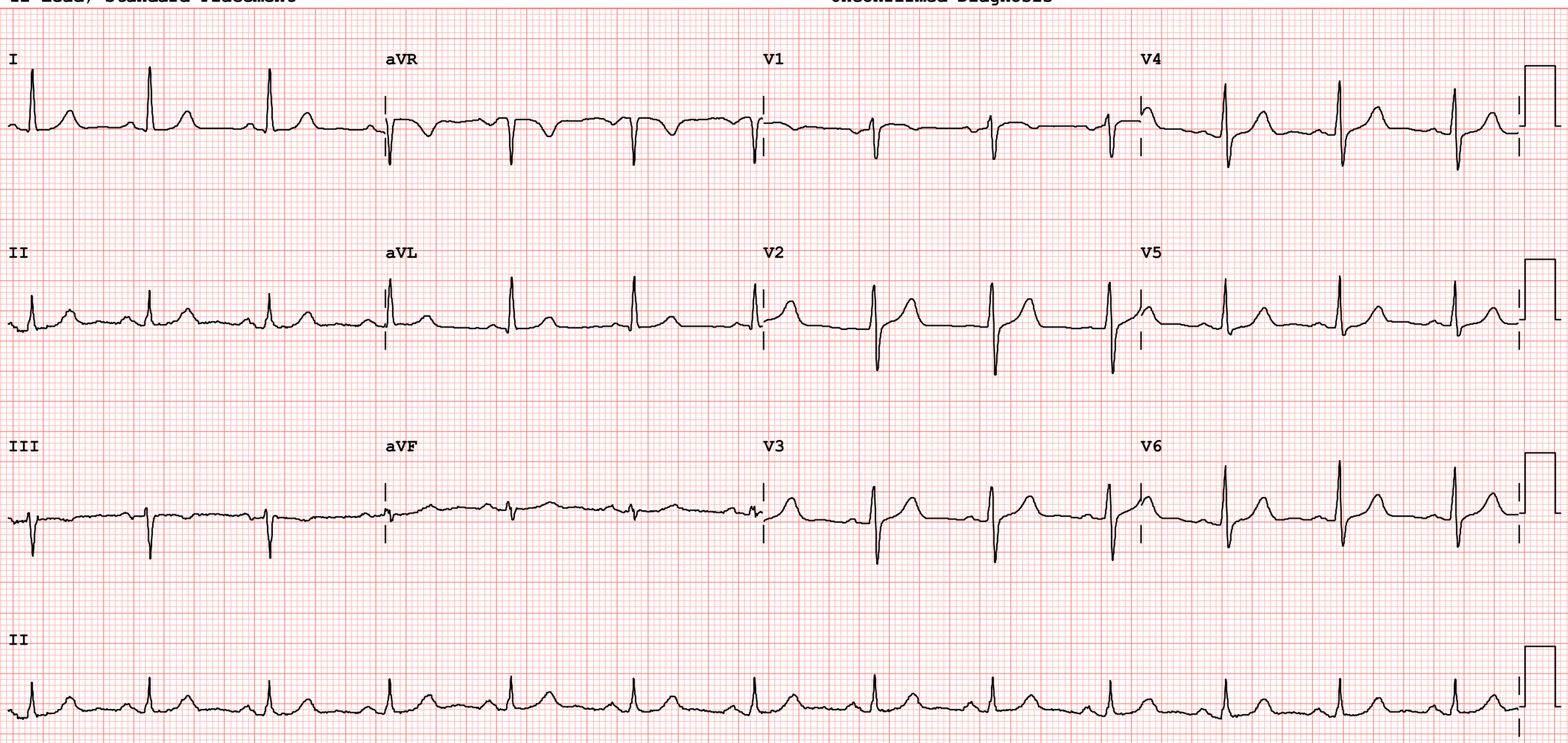
THALAPALLY MANOHAR 24/08/2020 15:39:13

50 Years Male SRINIVASA HEART CENTRE,HNK,WGL.

Rate	77	. SINUS RHYTHM	normal P axis, V-rate 50- 99
RR	779	. ABNORMAL R-WAVE PROGRESSION, EARLY TRANSITION	QRS area>0 in V2
PR	164		
QRSD	90		
QT	377		
QTcB	427		
QTcF	410		
--AXIS--			
P	40		
QRS	5		
T	28		

- OTHERWISE NORMAL ECG -

12 Lead; Standard Placement Unconfirmed Diagnosis



Device: Speed: 25 mm/sec Limb: 10 mm/mV Chest: 10.0 mm/mV F 60~ 0.15-150 Hz 100B CL? P?